

#### Available online at www.rajournals.in

# RA JOURNAL OF APPLIED RESEARCH ISSN: 2394-6709

DOI:10.31142/rajar/v4i10.05 Volume: 04 Issue: 10 October -2018 International Open Access ICV- 74.25

9

Impact Factor :5.985

Page no.- 2034-2038

# Large Right Ventricle Metastasis of Melanoma Disclosed by Tamponade

Nadia Bourzine<sup>1</sup>, Driss Britel<sup>2</sup>, Nawal Doghmi<sup>3</sup>, Mohamed Cherti<sup>4</sup>

ARTICLE INFO	ABSTRACT
Published Online:	Metastatic malignancies involving the heart occur more frequently than primary ones. Melanoma is
12 October 2018	the most common neoplasm that metastasize to the heart. The diagnosis is however usually made
	after the patient's death as clinical signs are discrete, non-specific or masked by other visceral
	metastases. We report a case of a 24-year-old patient diagnosed for metastatic malignant melanoma
	disclosed by cardiac tamponade. This case underlines the importance of using multimodality
Corresponding Author:	imaging approach to enable a quick and accurate diagnosis which can be followed by appropriate
Nadia Bourzine	treatment.

**KEYWORDS:** Malignant melanoma; cardiac metastases; transthoracic echocardiography; cardiac magnetic resonance imaging.

#### Introduction

Malignant melanoma is one of the most aggressive tumors, it is characterized by a high affinity for heart's tissue and metastasizes to the heart in nearly 64% of cases[1]. Most patients are at an advanced stage of the disease at the time of diagnosis of cardiac metastases, in some cases, a faster diagnosis may allow surgical resection to prevent heart failure or tumor reduction before chemotherapy [2]. However, metastatic melanoma, typically refractory to chemotherapy, carries a poor prognosis, especially with cardiac involvement.

# **Case Report**

A 24-year-old patient with a history of a malignant neck melanoma surgically removed 2 years ago, regular follow-up had been negative for disease recurrence. Currently, she was admitted in the emergency room of our hospital because of breath shortness,

Bilateral lower extremity edema, and frequent episodes of palpitations during the last month. On examination, patient was a febrile with a heart rate of 135 bpm, blood pressure of 100/65 mm Hg, respiratory rate of 21 breaths/min, and O<sub>2</sub> saturation of 95% on room air. Heart sounds were muffled. Neck palpation noticed multiple cervical lymph nodes. The chest was clear to auscultation the electrocardiogram showed sinus tachycardia with low voltages, while chest radiography revealed an enlarged cardiac silhouette. Our patient was anemic with hemoglobin level of 10 with no leukocytes is. All electrolytes were within normal limits.

Due to high clinical suspicion for cardiac tamponade, a bedside transthoracic echocardiography (TTE) showed a large pericardial effusion with diastolic compression of the right ventricle, Moreover ,it pointed out the presence of an irregular myocardial mass measuring 48×28 cm occupying large percentage of right ventricle, growing from the apex to just above the tricuspid valve, which seemed to infiltrate free wall of right ventricle with normal systolic function and an acceleration of the flow without obstruction (Fig.1). Immediate pericardiocentes is evacuated 1500 ml of hematic pericardial fluid, its analysis was suggestive of an exudative effusion and cytological examination showed more lymphocytes than neutrophils. Immun his to chemistry revealed the presence of macrophages but did not detect tumor cells.

ECG-triggered magnetic resonance imaging (MRI) of the heart was performed to characterize the cardiac mass. Steady state free procession (SSFP) cine vertical long axis and horizontal short axis showed heterogeneous and irregular mass that infiltrate myocardial wall of right ventricle (Fig.2,3), after the injection of gadolinium contrast agent, the mass showed intense and inhomogeneous enhancement, There still wasresidual pericardial effusion (Fig.4). Contrast-enhanced CT demonstrated media stinally mphadenopathy and numerous nodular pulmonary lesions, moderate ascites, pleural and pericardial effusion, findings that suggested the presence of metastases.

Ultrasound guided biopsy of the mass was performed and confirms melanocytic nature of cells.

After a multidisciplinary discussion, surgery was not achievable due to the severe and worsening condition of this patient. She started chemotherapy and succumbed 2 months later because of cardiorespiratory arrest, most likely due to cardiac arrhythmia.

## **Discussion**

Malignant melanoma is the type of tumor with greatest affinity for heart tissue during metastatic dissemination. Some studies of autopsy cases describe its presence in up to 40% of the patients with disseminated disease[3]. Cardiac metastasis of melanoma generally follow silent course, and occurs in advanced neoplastic disease.

The four pathways of cardiac invasion are retrograde lymphatic extension, hematogenous spread, direct contiguous extension, and transvenous extension [4]. Generally, a melanoma is disseminated by means of hematogenous spread to the myocardium and epicardium via the coronary arteries or, less frequently, from the vena cavae[5]. Because microcirculation in the lungs and liver filters out most of the cancerous cells, these cells rarely reach the coronary arteries. Thus, hematogenous metastases to the heart and pericardium are often associated with hematogenous metastases to other organs [6].

Cardiac metastases from melanoma are rarely diagnosed because most patients (90%) are asymptomatic [7]. When present, the clinical signs and symptoms of cardiac metastases are nonspecific and include fatigue, superior vena cava syndrome or congestive heart failure, cardiac arrhythmia, pericardial effusion, obstructed right ventricular inflow or outflow, and transient ischemic attack [8]. Arrhythmia remains the most common clinical sign of cardiac metastases [9], and its sudden appearance raises the possibility of cardiac metastatic involvement. Tumor involvement and its consequences (cardiac tamponade, congestive heart failure, coronary artery invasion, sinoatrial node invasion) are the cause of death in one-third of patients with cardiac metastases [10].

When diagnosed by imaging, metastatic melanoma of the heart is typically a lobular mass that may be intracavitary or may involve the myocardium or pericardium. The right heart is more commonly involved, compared to the left heart, possibly because the pulmonary microcirculation filters hematogenous spread of tumor [11].

Because of its high sensitivity and widespread availability, transthoracic echocardiography is often the first imaging test performed when cardiac metastases are suspected, or when non specific cardiac findings are present on physical examination. Magnetic resonance imaging (MRI) is advantageous because of its superior contrast resolution. MRI provides high-resolution anatomic detail and may clarify anatomic relationships better than ultrasound [12]. it differentiates between cardiac tumor and other spaceoccupying lesions such as intracardiac thrombus, the most encountered lesion. Tumor extent may better be determined because melanin is a natural paramagnetic substance and causes T1 shortening, melanoma is classically T1 hyperintense and T2 hypointense [13]. However, only a minority of melanoma metastases demonstrate these classic findings [14,15]. In our case, mass have a very heterogeneous signal in T1w and T2w images.

A total body computed tomography (CT) was performed for cancer staging. The overall sensitivity of CT for metastatic melanoma is 58% and the specificity is nearly 70% [16].

The pathologic diagnosis of metastatic melanoma to the heart may be problematic. Cytologic examination of pericardial fluid may be performed, however, this is frequently nondiagnosed, as cytology is positive only 44%-65% of suspected malignant pericardial effusions [17]. Histologic diagnosis may be obtained by ultrasound-guidedbiopsy of cardiac masses to confirm pathological diagnosis.

There are few therapeutic options for most patients with cardiac metastases because of the diffuse metastatic involvement and the limited benefit of chemotherapy. For a minority of patients, surgical resection may be an option, typically employed to prevent rapid cardiac decompensation in case of isolated cardiac involvement or compromised tumor. In our case, prognosis of patient was poor due the advanced stage of his disease, consequently, chemotherapy was unsuccessful.

#### Conclusion

If patients with history of malignant melanoma present with cardiac symptoms, clinicians should always consider the possibility of cardiac metastasis and perform further investigations, such as echocardiography orideally MRI. Early diagnosis and prompt treatment can at least be palliative if not curative.

## **Consent:**

A written informed consent was obtained from patient for the publication of this paper

## **Conflict of interest:**

The authors declare that they have no competing interest

## **List of abbreviations:**

TTE: Transthoracic echocardiography
MRI: Magnetic resonance imaging
SSFP: Steady state free procession
CT: Computed tomography
T1w: T1 weighted image

#### References

- 1. latt EC, Heitz DR. Cardiac metastases. Cancer 1990;65:1456–59.
- 2. Houmsse M, Raman SV, Leier CV, et al. Metastatic melanoma of the left ventricle: Cardiac imaging in the diagnosis and surgical approach. Int J Cardiovasc Imaging 2004; 20: 523-6 [Discussion 527-8].
- 3. Glancy DL, Roberts WC. The heart in malignant melanoma: a study of 70 autopsy cases. Am J Cardiol 1968: 21:555 7.
- 4. Schoen FJ, Berger BM, Guerina NG. Cardiac effects of noncardiac neoplasms CardiolClin 1984; 2:657–670.

# "Large Right Ventricle Metastasis of Melanoma Disclosed by Tamponade"

- Weiss L. An analysis of incidence of myocardial metastasis from solid cancers. Br Heart J 1992; 68:501–504.
- Chiles C, Woodard PK, Gutierrez FR, Link KM. Metastatic involvement of the heart and pericardium: CT and MR imaging. Radio Graphics 2001; 21:439-449.
- Glancy DL, Roberts WC. The heart in malignant melanoma: a study of 70 autopsy cases. Am J Cardiol1968; 21:555-571.
- 8. Gibbs P, Cebon JS, Calafiore P, Robinson WA. Cardiac metastases from malignant melanoma. Cancer 1999; 85:78–84.
- Waller BF, Gering LE, Branyas NA, Slack JD. Anatomy, histology, and pathology of the cardiac conduction system—part IV.ClinCardiol1993; 16:507-511.
- MacGee W. Metastatic and invasive tumours involving the heart in a geriatric population: a necropsy study. Virchows Arch A Pathol Anat Histopathol 1991; 419:183-189.
- 11. Wood A, Markovic SN, Best PJ, et al. Metastatic malignant melanoma manifesting as an intracardiac mass. Cardiovasc Pathol 2010; 19:153-7.

- 12. Freedberg RS, Kronzon I, Rumancik WM, et al. The contribution of magnetic resonance imaging to the evaluation of intracardiac tumors diagnosed by echocardiography. Circulation 1988; 77:96-103.
- [13] Crean AM, Juli C. Diagnosis of metastatic melanoma to the heart with an intrinsic contrast approach using melanin inversion recovery imaging. J Comput Assist Tomogr 2007; 31:924-30.
- Mousseaux E, Meunier P, Azancott Setal. Cardiacmetastatic melanoma investigated by magnetic resonance imaging. MagnReson Imaging1998;16:91-5.
- Isiklar I, Leeds NE, Fuller GN, et al. Intracranial metastatic melanoma: Correlation between MR imaging characteristics and melanin content. AJR 1995; 165:1503-12.
- Swetter SM, Carroll LA, Johnson DL, Segall GM. Positron emission tomography is superior to computed tomography for metastatic detection in melanoma patients. Ann Surg Oncol 2002.
- Wilkes JD, Fidias P, Vaickus L, et al. Malignancyrelated pericardial effusion. 127 cases from the Roswell Park Cancer Institute. Cancer1995; 76:1377-87.

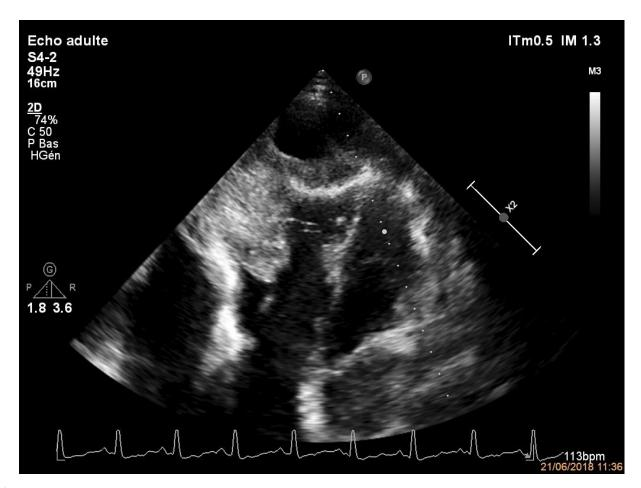

**Figure1:** Transthoracic echocardiography (TTE),4-chamber view revealsirregular myocardial mass measuring 48× 28 cm, occupying large percentage of right ventricle with a large amount of circumferential pericardial effusion.

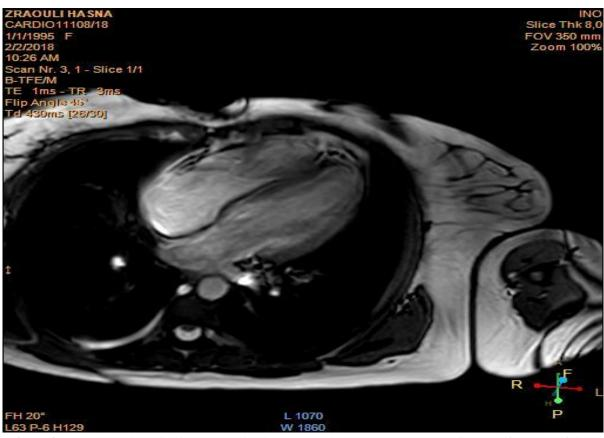

**Figure 2:** 4-chamber view cine image showing irregular and heterogeneous mass infiltrating free wall of right ventricle and extends to right apex.

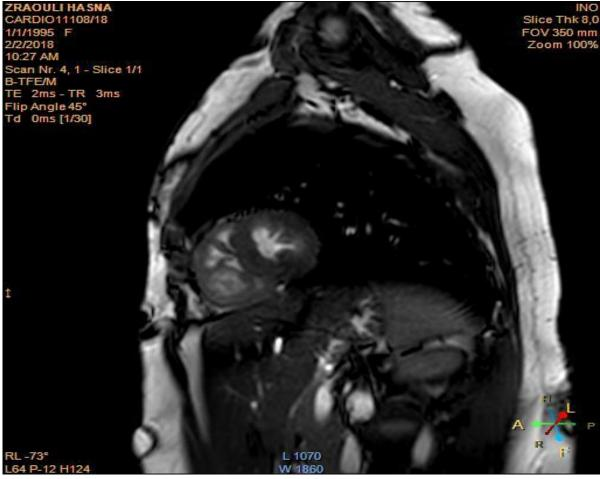

Figure 3: short axis view cine image showing the mass that nearly fill the right ventricle

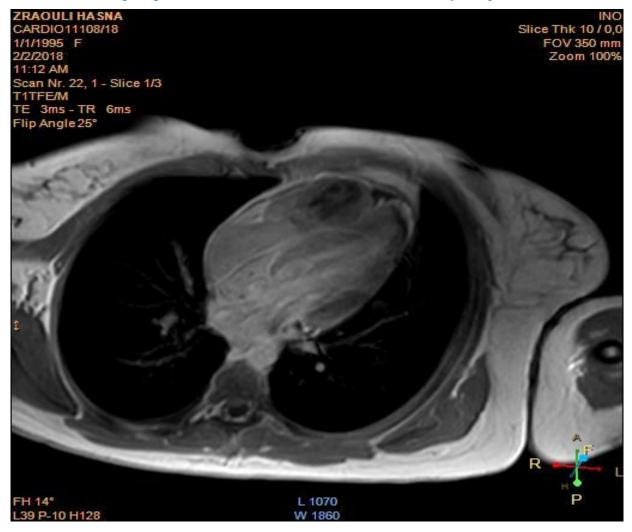

**Figure 4:** MRI after the injection of gadolinium on4-chamber view shows an inhomogeneously hyperintense contrast enhancement of the pathologic mass predominantly peripheral.